USPA - Speech Recognition Program Mapping Tool to Align an Audio File to Verbatim Text USSN 10/014,677-Inv. J. Kahn et al Dkt.9761730-0016 - 1/8

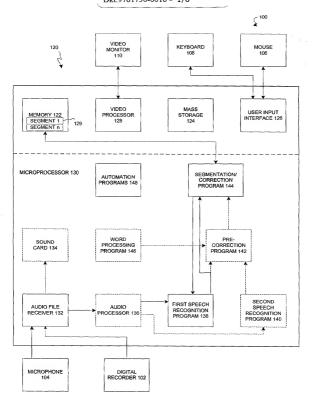

FIG. 1

USPA - Speech Recognition Program Mapping Tool to Align an Audio File to Verbatim Text USSN 10/014,677-Inv. J. Kahn et al Dkt.9761730-0016 - 2/8

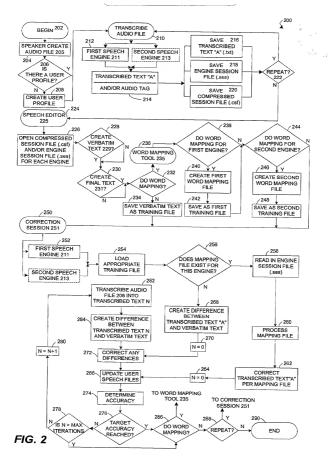

Program Mapping Tool to Align an Audio File to Verbatim Text USSN 10/014,677-Inv. J. Kahn et al ·Dkt.9761730-0016 - 3/8



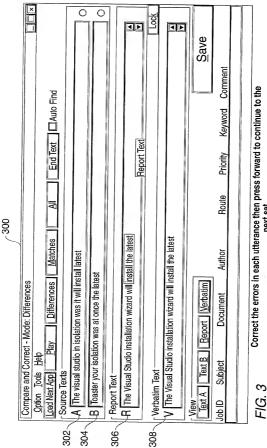

Correct the errors in each utterance then press forward to continue to the

USPA - Speech Recognition Program Mapping Tool to Align an Audio File to Verbatim Text USSN 10/014,677-Inv. J. Kahn et al Dkt.976/1730-0016 - 4/8



× 1	% Accuracy	606 tor Smith.	Hart died as mildly enlarged. There are prominent barking of the locked Laura Lund fields. Finding and neighbors back to rescitual and Loma or scarring. The right line is clear. There is no evidence to for undefining tumor, And the tunnel now it may add degenerative changes are the spine and shoulders. Fallout South and letinal and 46 weeks if it fighis to.	Impression: no definite evidence for active in London.	×	809	for Smith.	Hard dee as mindly relatinged. There are prominent banking of the locked Laura Lund fields. Finding and heighbors back to residual and Lunra or scarring. The right line is clear. There is no evidance to for undefining tumor. And the tumnal may it	may add degenerative changes are the spine and shoulders. Fallout South and lateral and 46 weeks if it fights to.	mpression: no definite evidence for active in London.	3 Vocab: LS English Voc
<u>600</u> TwoEnginesLoaded   File Edit View Options Tools Window Help   ← ▶ ■ ▶   ○   ♠   ← ♦ ▶ ○ ○	(☐Secondary Transcribed Text /////☐☐x ☐ Uertratim Text - 100.00% Accuracy ra 目 6 內 內 長	Chest and lateral 610 604 History: Himalayan. Referring physician Thatcher Smith.	Heart size is midly enlarged. There are prominent marking of the fower lung fields. Findings may represent residual pneumonia or scarding. The right lung is clear. There is no evidence for underfining tumor. Incidental note is made and degenerative charges are the spine in shelters. Follow-up Fallout South and degenerative charges are the spine in shelters. Follow-up Fallout South and degenerative charges are the spine in shelters.	Impression: no definite evidence for actve pneumonia.   Impression: no definite	□ Transcribed Text □ □ Trnal Text □ □ Trnal Text □ □ □ □ □ □ □ □ □ □ □ □ □ □ □ □ □ □ □	lia. 602 History: pneumor	Referring physician: <u>doctors met.</u> Harf fleg as midle enland. Then are manifored backing of the state of th		oulders.	Impression: no definite evidence for actve in London.	OVR               U   UserID: 00000002   Author: Mickey     Language: 1033

USPA - Speech Recognition Program Mapping Tool to Align an Audio File to Verbatim Text USSN 10/014,677-Inv. J. Kahn et al Dkt.9761730-0016 6/8

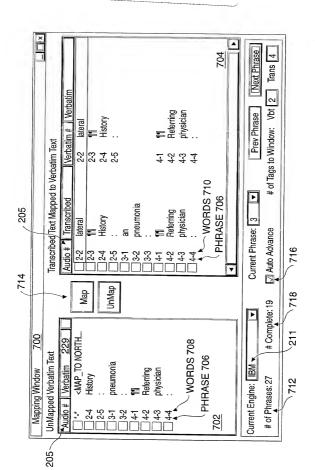

FIG. 7

USPA - Speech Recognition Program Mapping Tool to Align an Audio File to Verbatim Text USSN 10/014,677-Inv. J. Kahn et al Dkt.9761730-0016 - 7/8

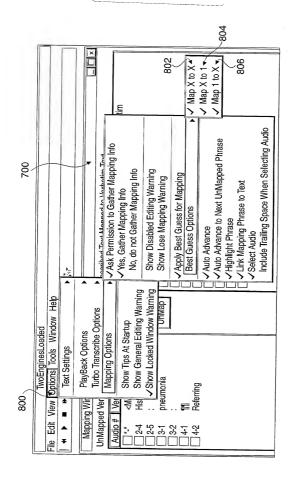

FIG. 8

USPA - Speech Recognition Program Mapping Tool to Align an Audio File to Verbatim Text USSN 10/014,677-Inv. J. Kahn et al Dkt.9761730-0016 - 8/8

200	Transcribed Text (CSUSA_Secsion_IBm-3.cs) 98.82% Accuracy	2 4 6 A C	Just and lateral	History/an amnoria.	Referring physician; doctors met.	Hart died as midty enlarged. There are prominent banking of the locked Laura Lund fields. Finding and	negloos back to escular and Lord or Scarring. The fight lines creed, there is no enturence to nor underlining furnor. And the turnet now it may add degenerative changes are the spins and shoulders. Fallout South and listed and 40 weeks if it fits to.	Impressors no definite evidence for active in Landon.	2   Nestedain Text - 10,0,0,0% Accuracy	Just and lateral	History foreumonia.	Referring physician: Doctor Smith.	Hart died as muth enlarged. There are promorent banking of he tocked Laura Lund felds. Finding and neighbors back to resolute and Lonna or scarring. The right line is clear, There is no evidence to for	underfung tumor. And the tumel now it may add degenerative changes are the spine and shoulders. Fallout South and lateral and 46 weeks if it lights to.	Impression: no definite evidence for active in London.		Trial tert A	History/Insumonia.	Referring physician: Doctor Smith.	Hert died as milly erkeigel. There are prominent banking of the locked Learn Lund felds. Finding and neighbors the force feed and Lorins or scaring. The right files is base. There is no evidence to the underfining larvos, And the tunnel root if may and degenerative changes are the spine and shoulders. Fallbut South and learnel and 46 needs lift lights to.	impressions no definite evidence for active in London.	000002 Aufror Mickey, Debtee Language en_us (voolsb.Defeuit Moodifest, 11-16-2001)
File Edit View Options Tools Window Help		UnMapped Verbatim Text Transcribed Text Mapped to Verbatim Text	4	Co. MAP_TO NORTH. Map C.2.2 lateral 2.2 lateral	Indian Care History 24	. s	¶ □ 3-2 pneumonla Referring □ 3-3 :			<b>▲</b>	Current Engine: [BMV8   🔻 Current Phrase: 3 💌 Prev Phrase [Next Phrase]	# of Phrases: 27 # Complete: 26 12 Auto Advance # of Tags to Window; Vot 2 Trans 4	Decordary Transcher Text (CSUSA, Sesson, Drayon-1,622) -54.12% Acourso	Chest and kickal	History/Himalgran.	Referring physician Thatcher Smith.	Helst side in cheldegad. These proprieted and the left lotes the left Freder properted. The left lotes the configuration of the left lotes the lotes the left lotes the lotes th	Impression: no definite evidence for active pneumonia.	Referring	Hart do Hart d	ssodul	

16.5